

EDAN U50

Clinical Images



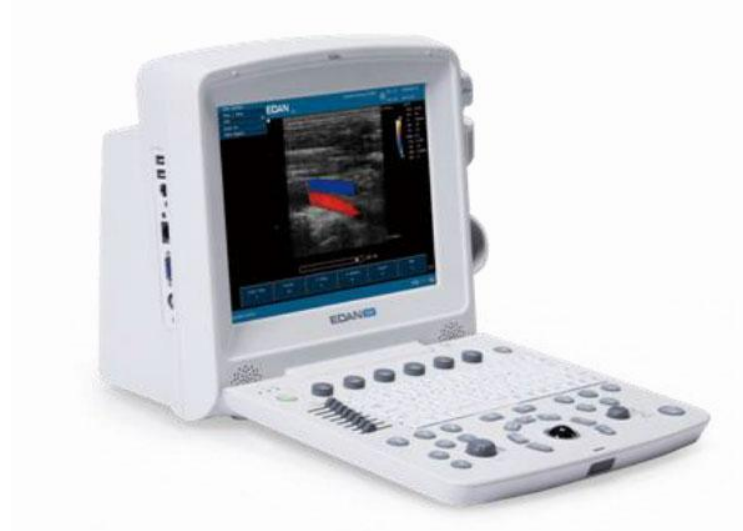

# Abdomen / EDAN U50



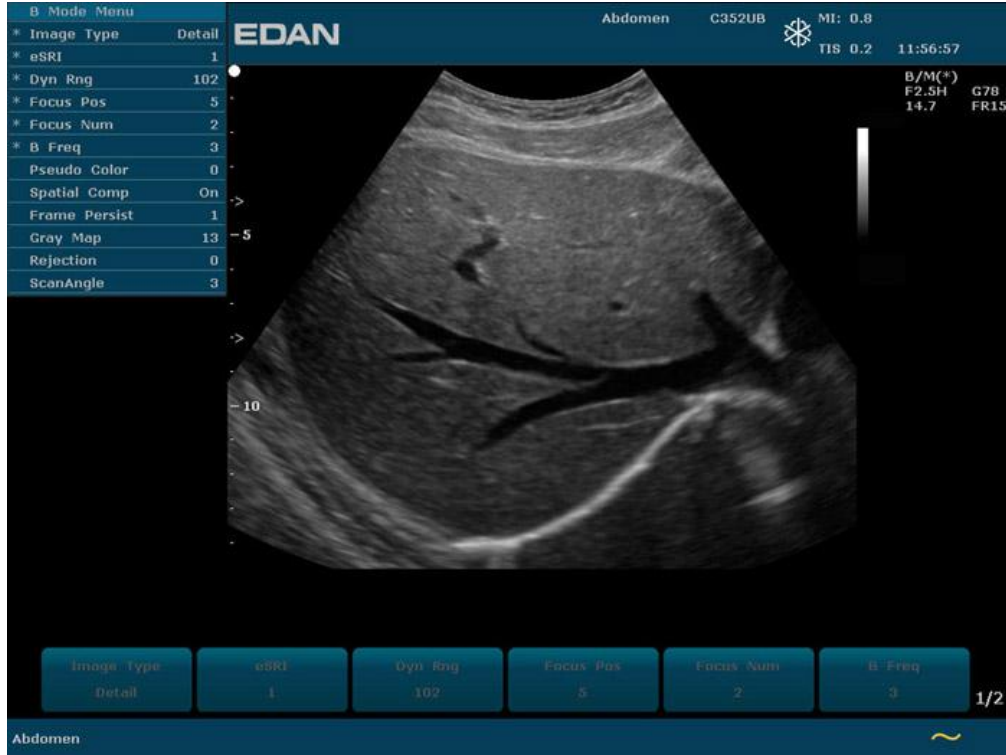

Hepatic Veins

# Abdomen / EDAN U50



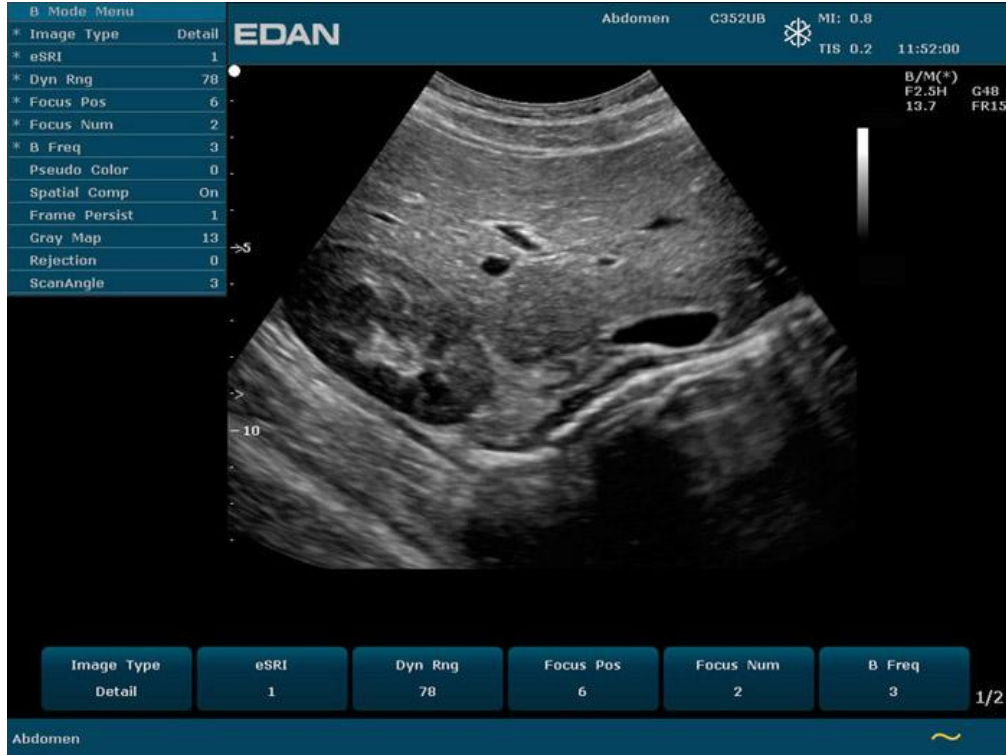

Liver - Kidney.

# Abdomen / EDAN U50



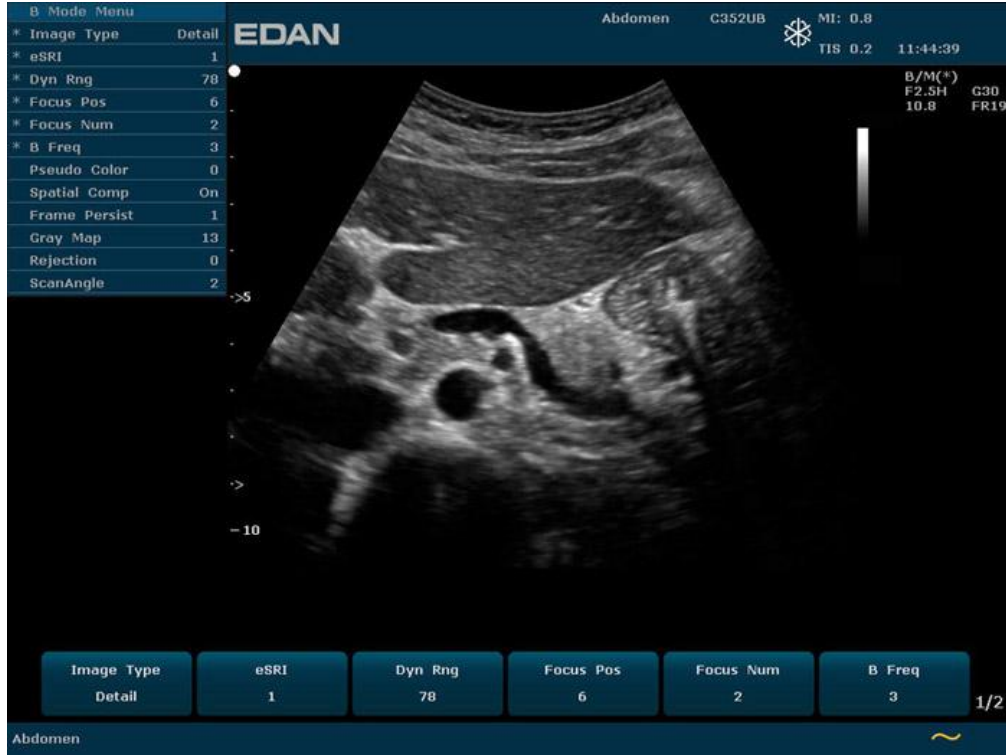

Pancreas

# Abdomen / EDAN U50



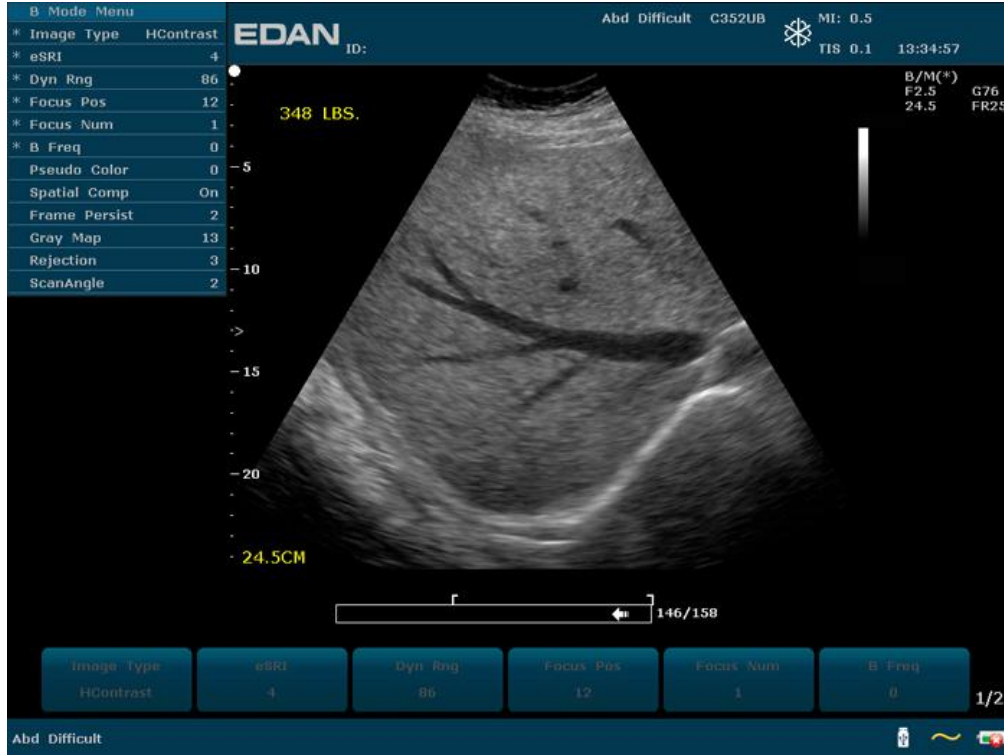

-60 BMI - 348 lbs

# Abdomen / EDAN U50



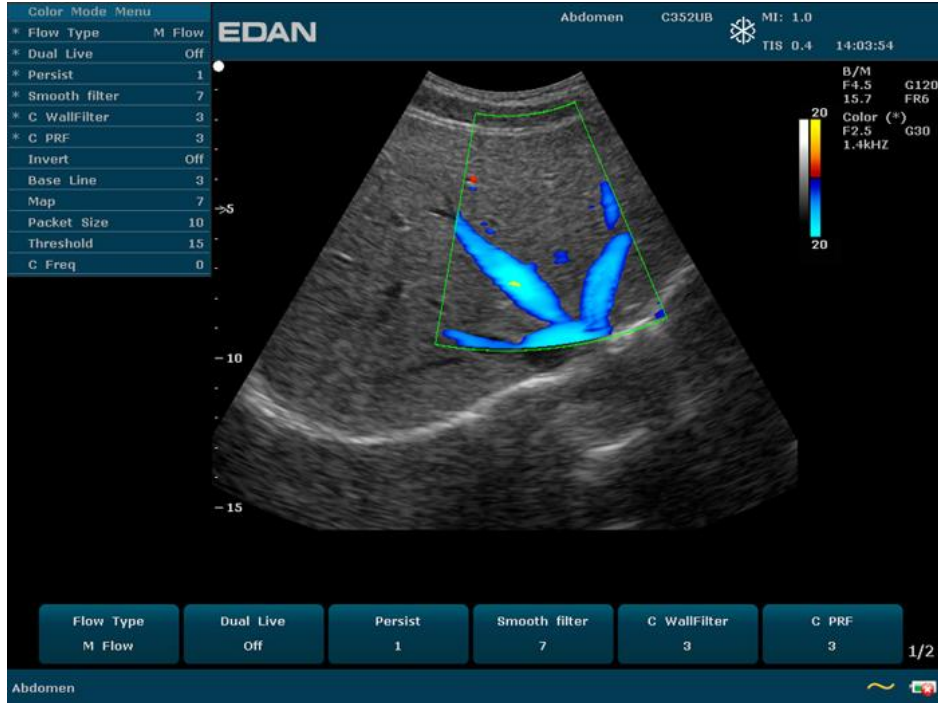

Hepatic Veins

# Abdomen / EDAN U50



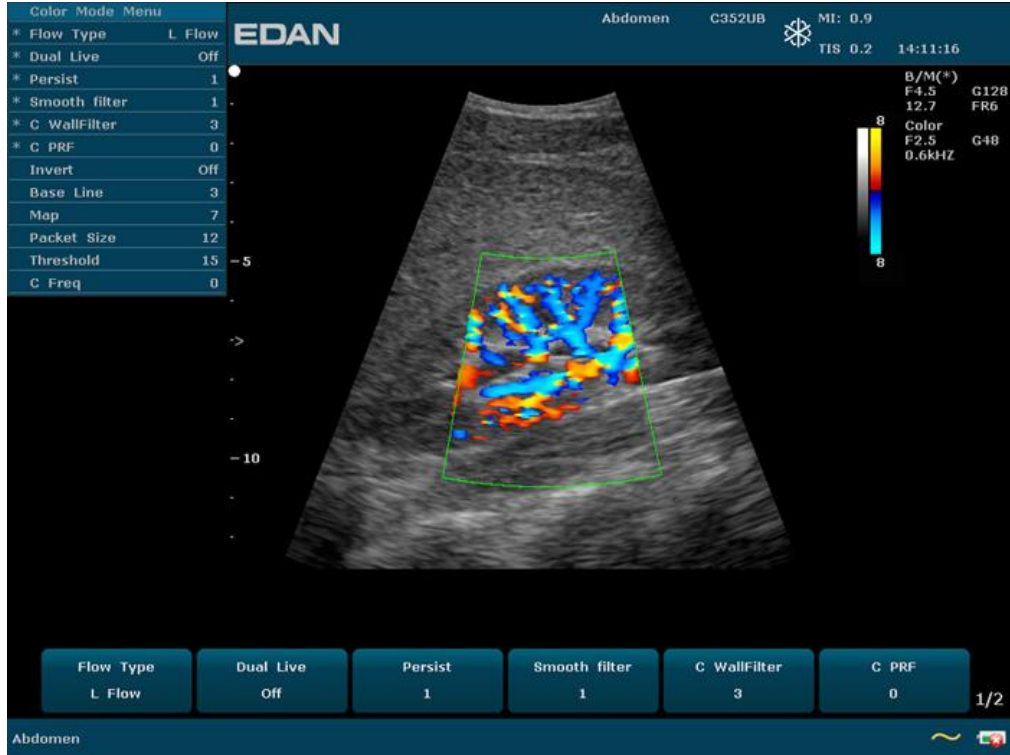

Renal Color Doppler

# Cardiac / EDAN U50



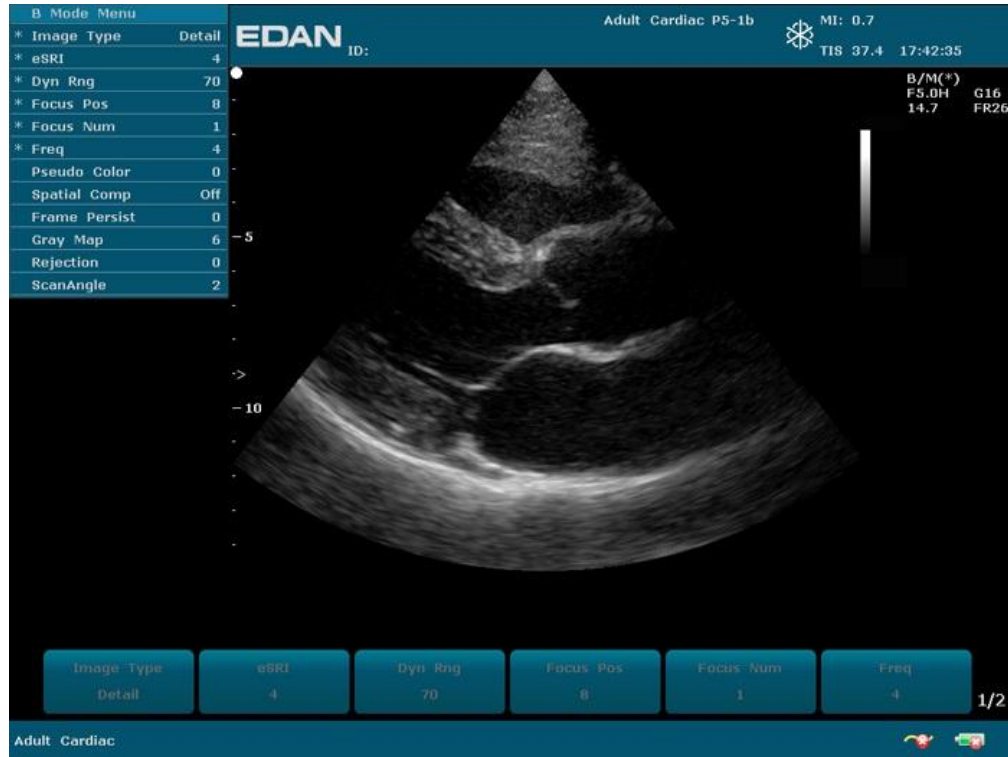

Parasternal long axis

# Cardiac / EDAN U50



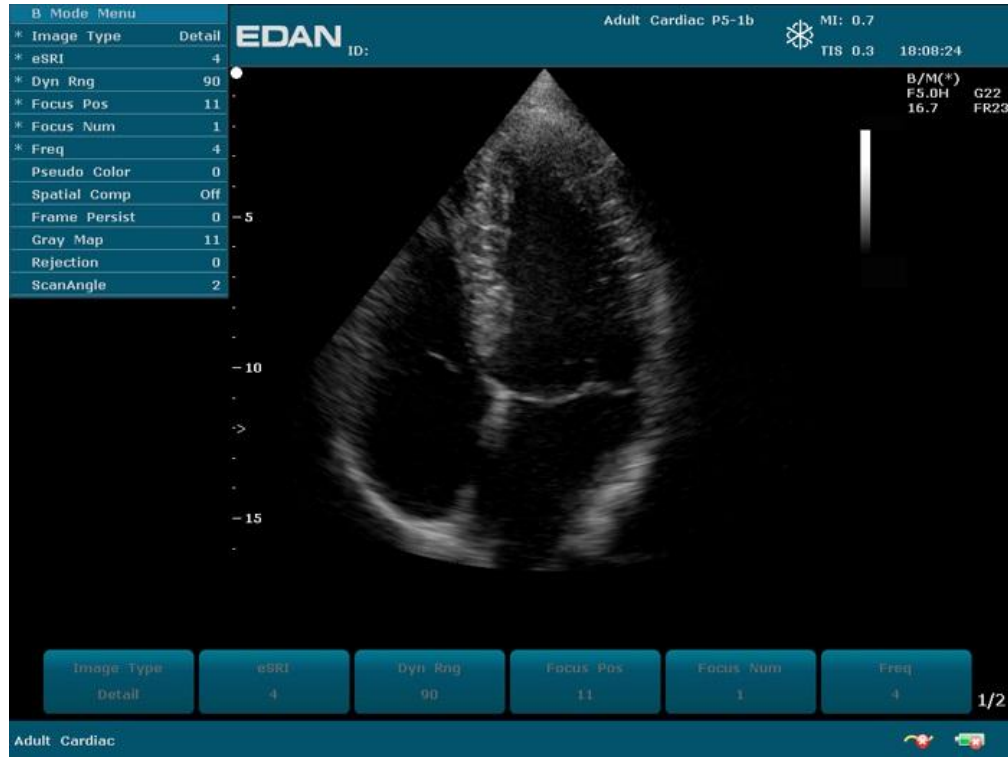

Apical 4-ch - mitral valve prolapse

# Cardiac / EDAN U50



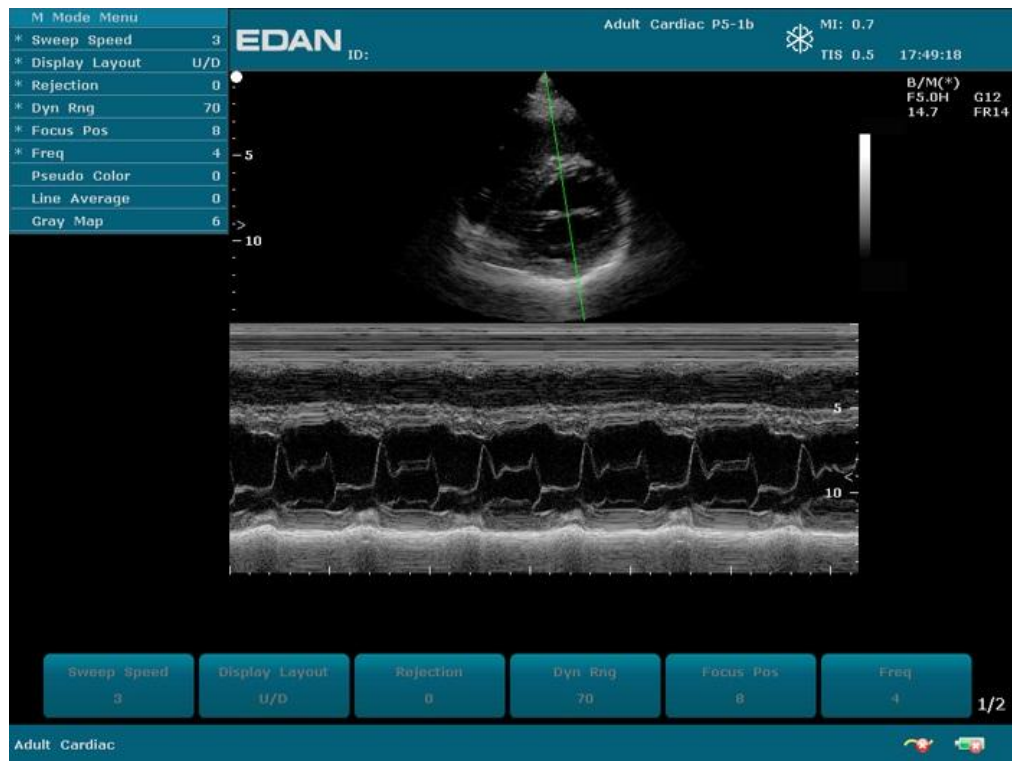

Mitral M-mode

# Cardiac / EDAN U50



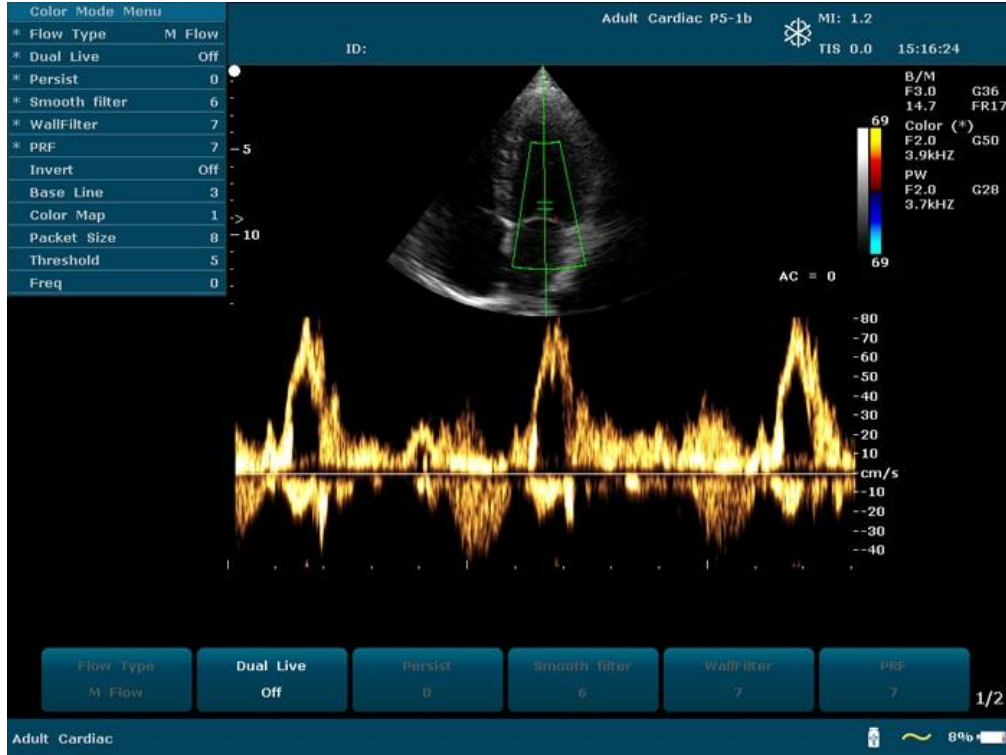

Mitral valve inflow - PW Doppler

# Cardiac / EDAN U50



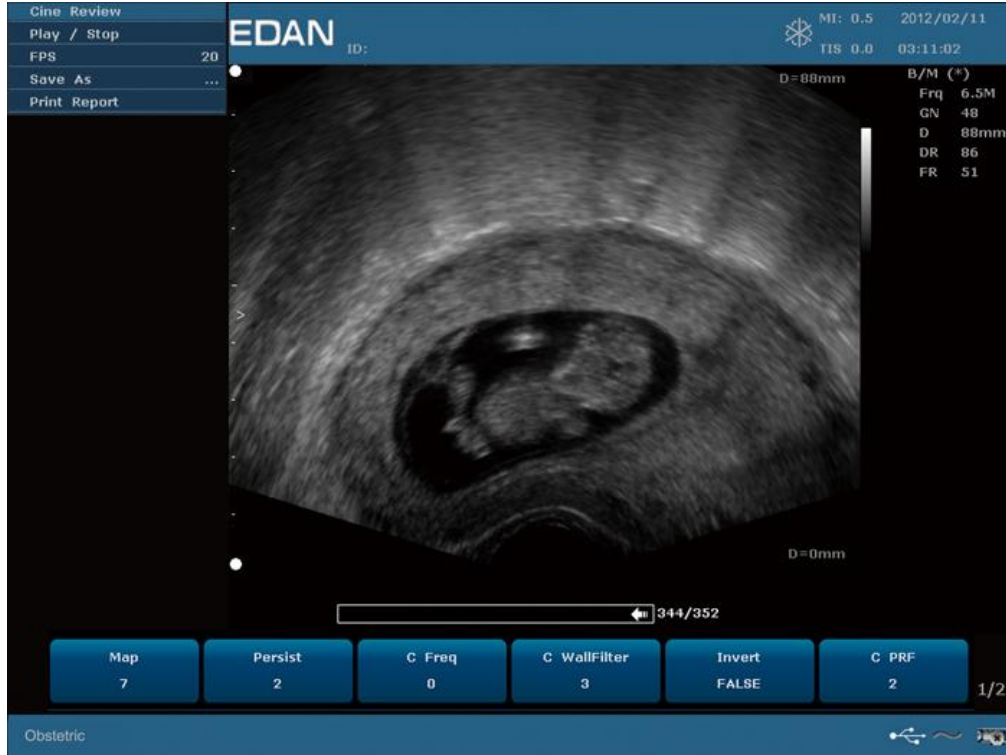

Transvignal Scan of Fetus mask adj

# OB & GYN / EDAN U50



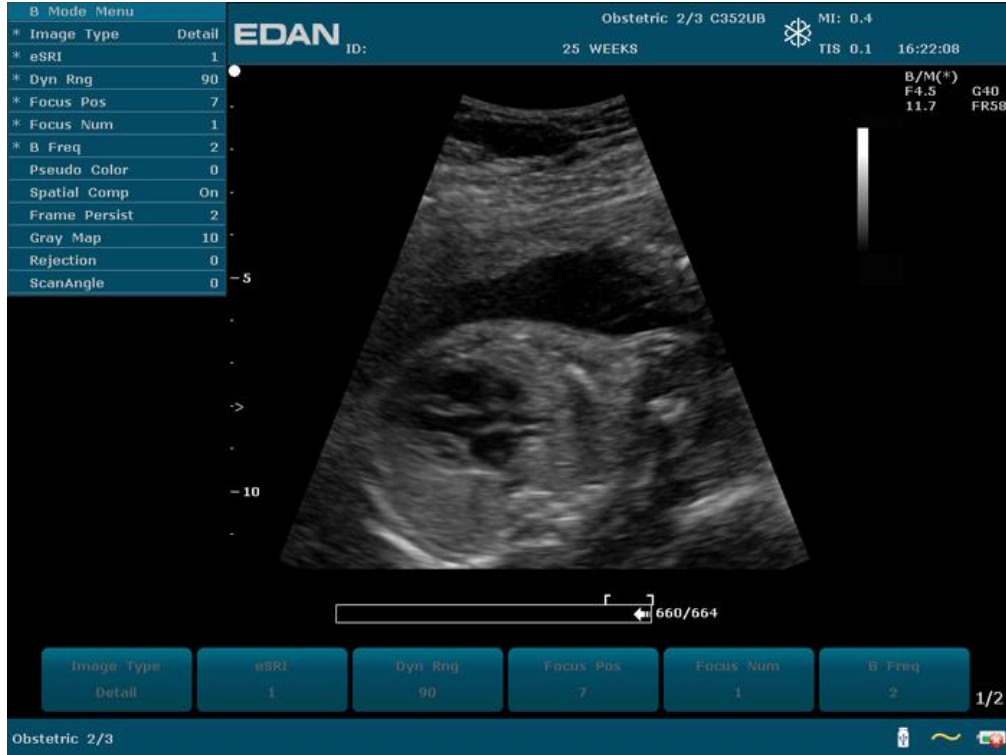

25 Week Fetal Heart

# OB & GYN / EDAN U50



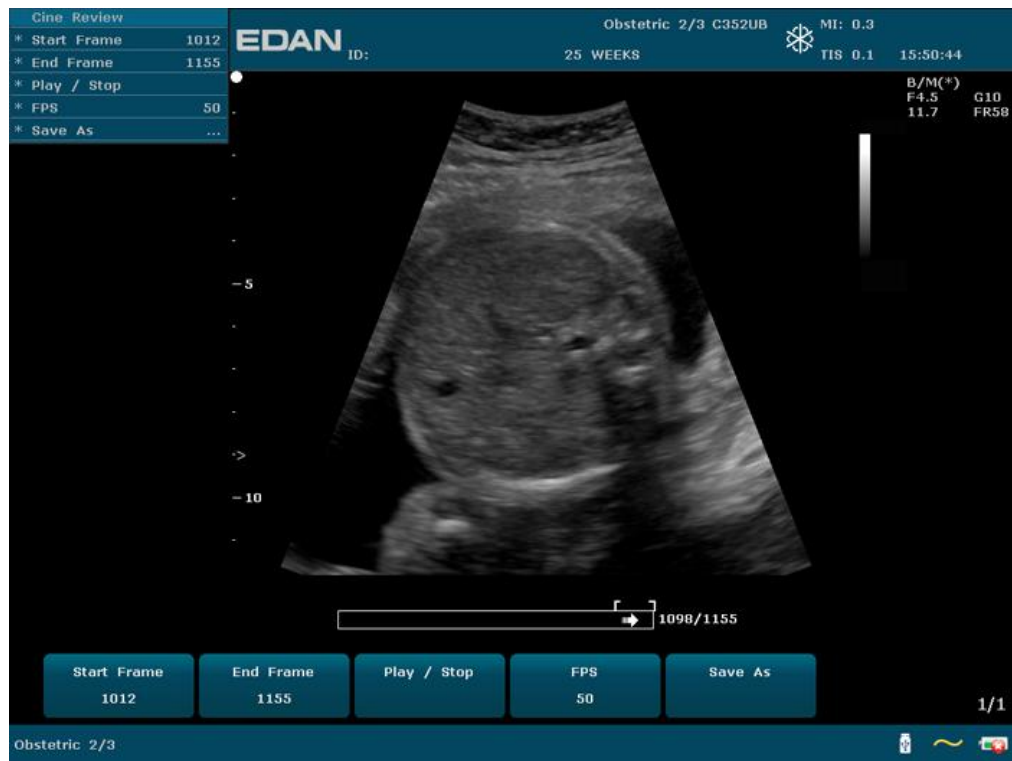

25 weeks

# OB & GYN / EDAN U50



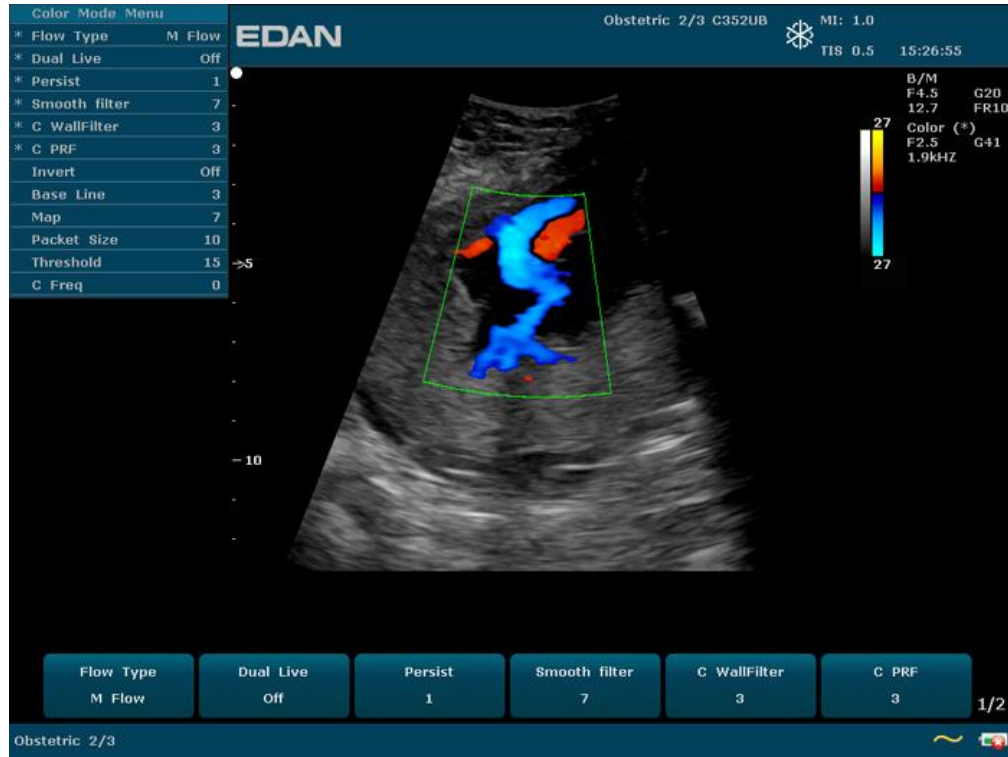

Color Doppler - umbilical cord

# OB & GYN / EDAN U50



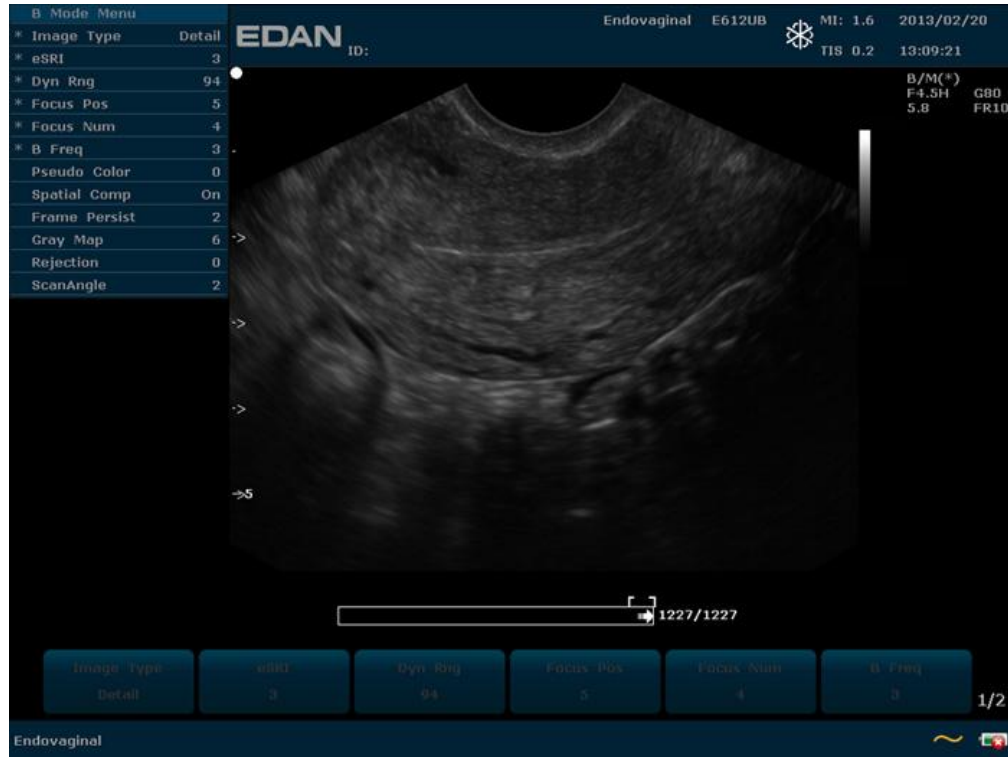

Endovaginal - endometrium



# OB & GYN / EDAN U50



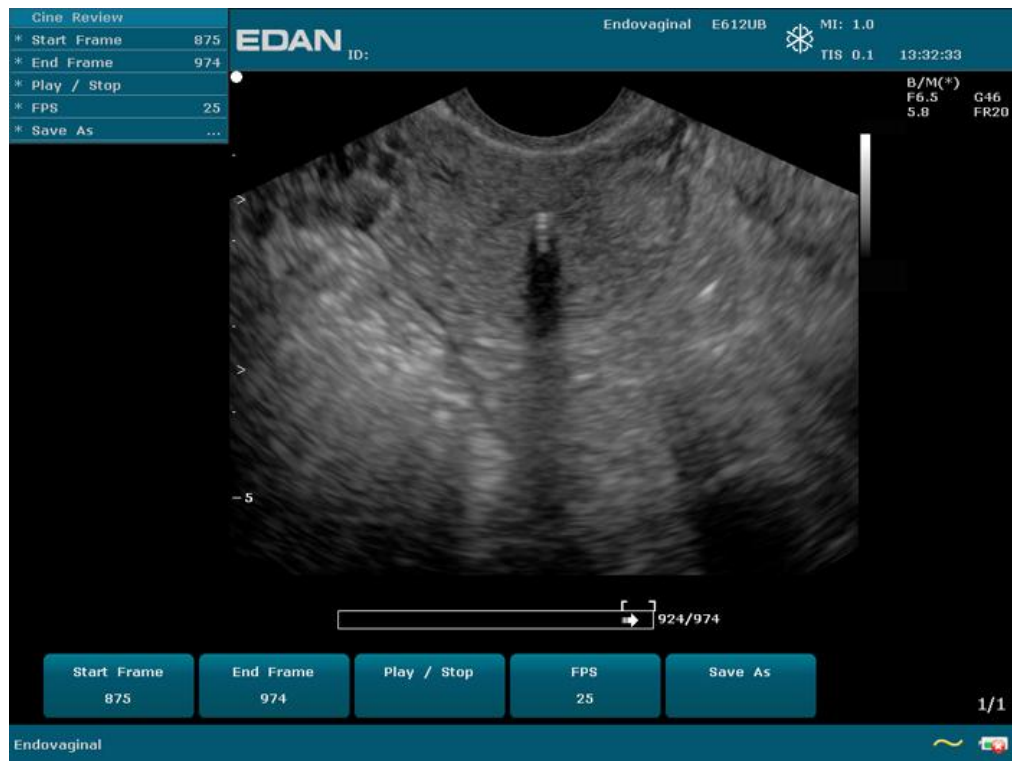

Endovaginal - IUD

# OB & GYN / EDAN U50



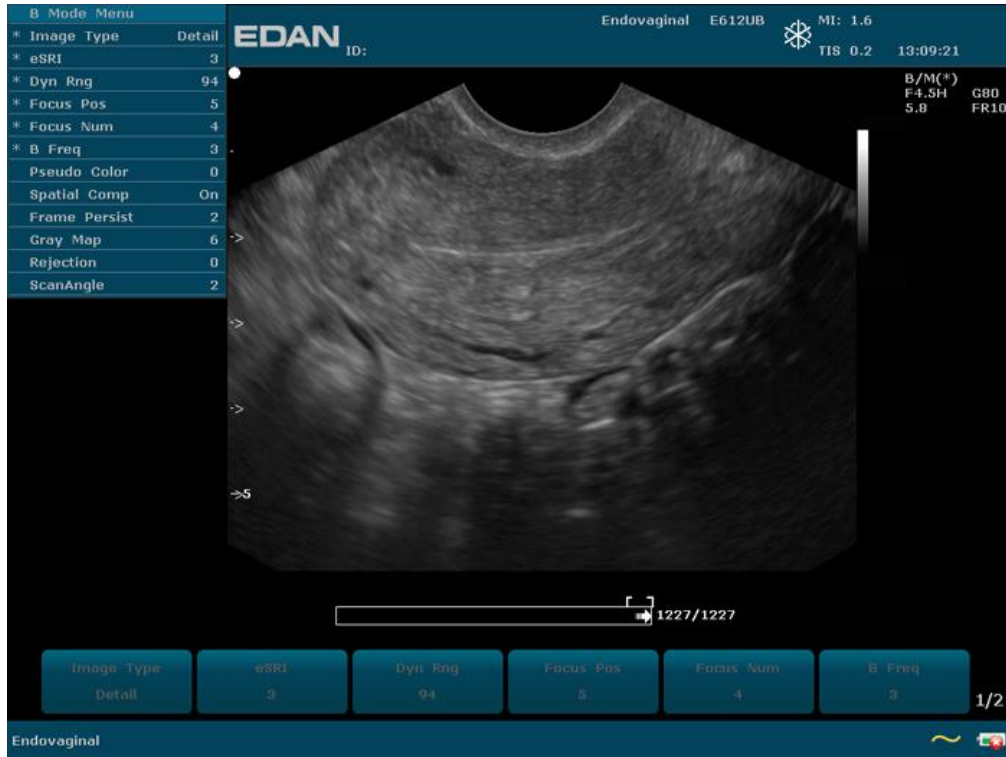

Endovaginal - Uterus and Ovary

# OB & GYN / EDAN U50



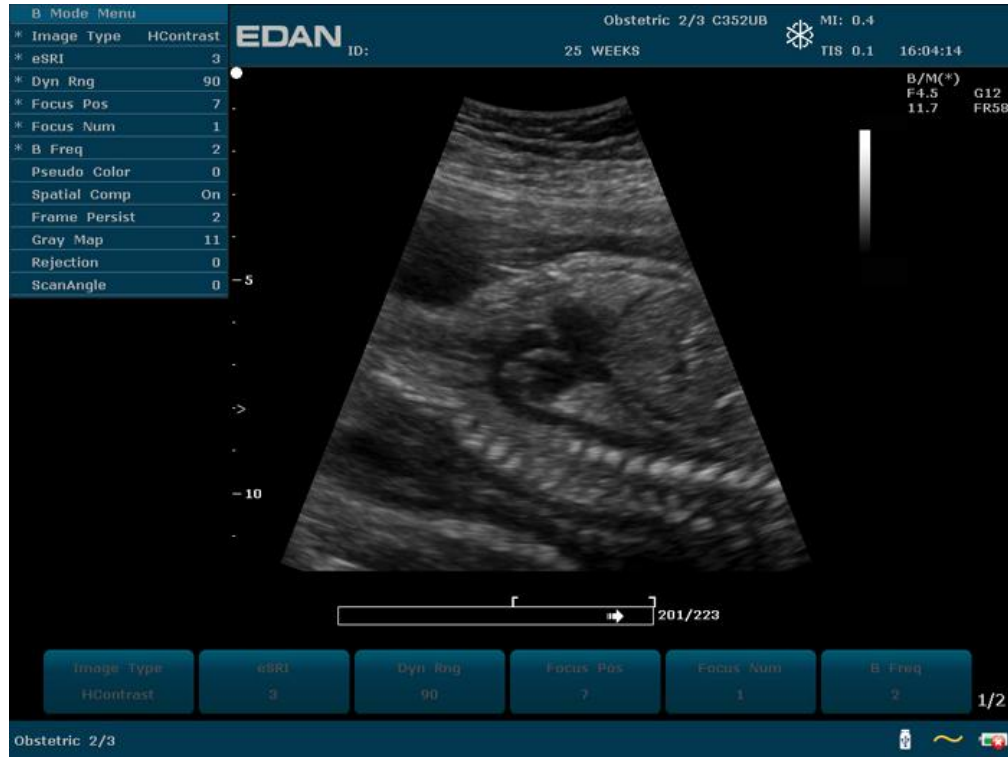

Fetal aortic arch

# OB & GYN / EDAN U50



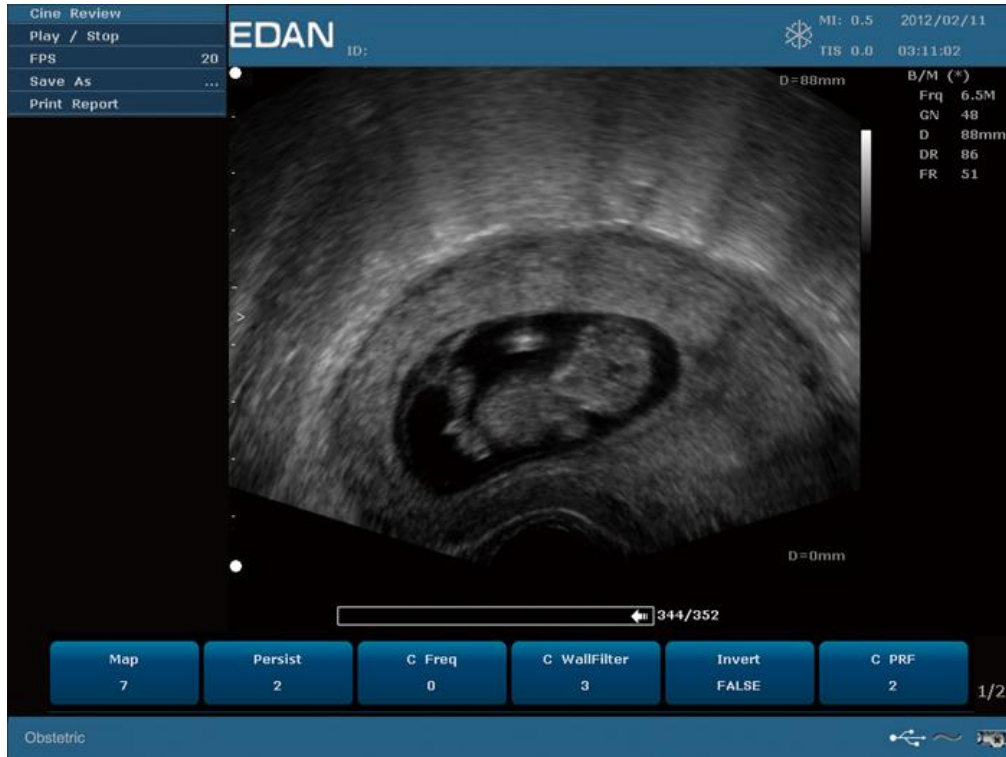

First trimester - endovaginal

# OB & GYN / EDAN U50



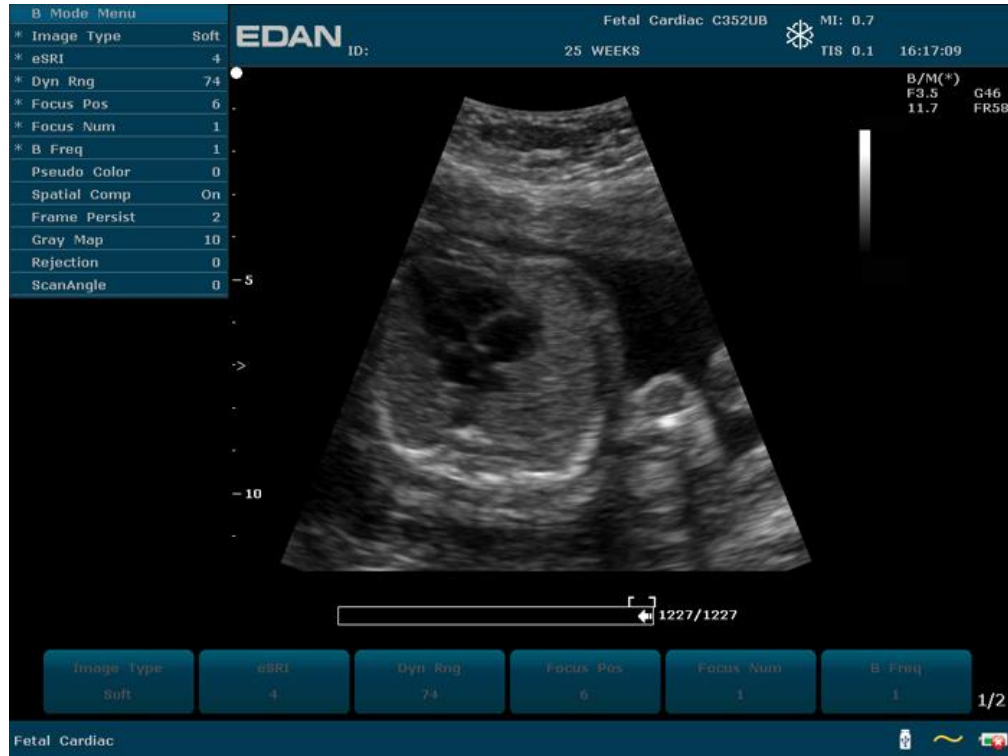

Four-chamber heart

# OB & GYN / EDAN U50



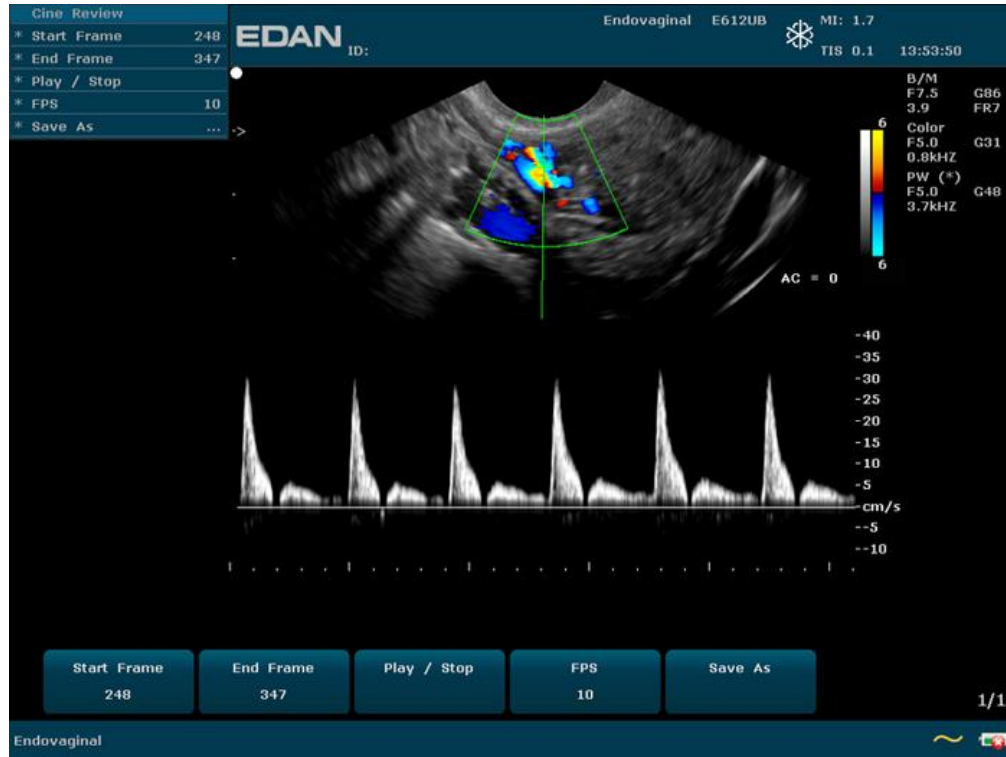

Uterine artery-endovagina

# Small Parts & Musculoskeletal / EDAN U50



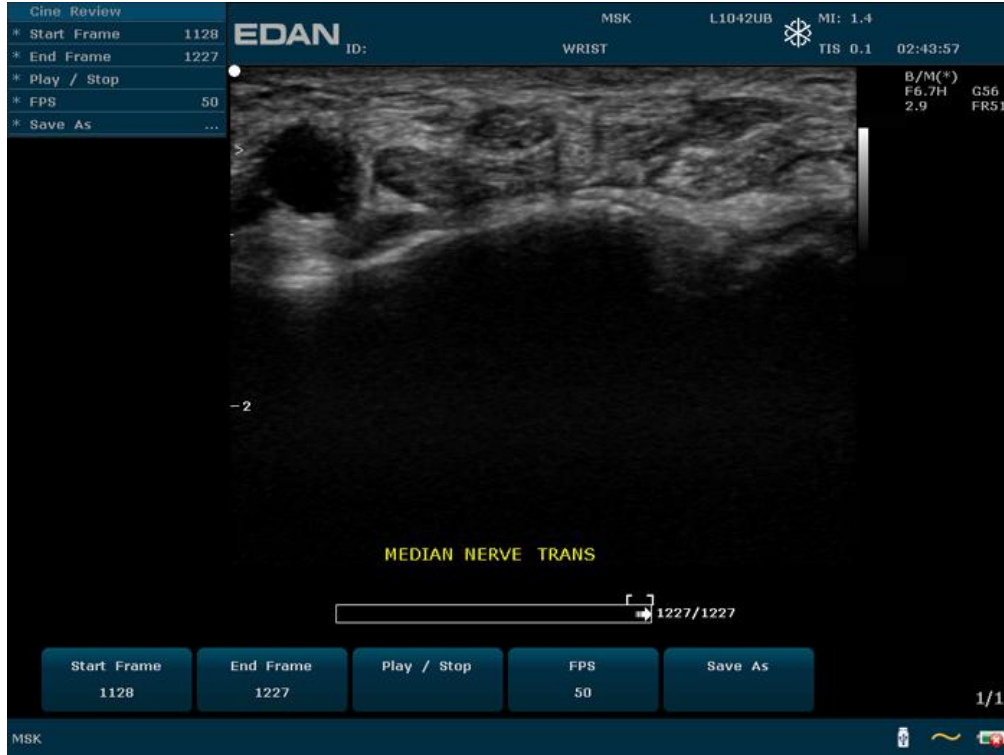

Transverse Median Nerve

# Small Parts & Musculoskeletal / EDAN U50



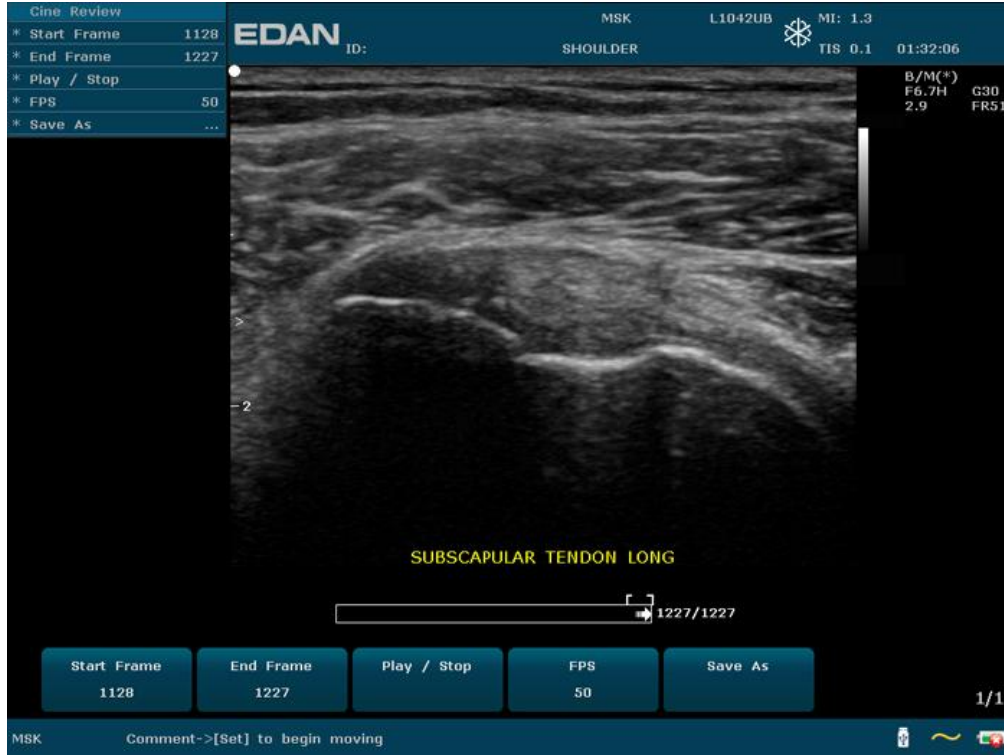

Subscapularis Tendon



# Small Parts & Musculoskeletal / EDAN U50

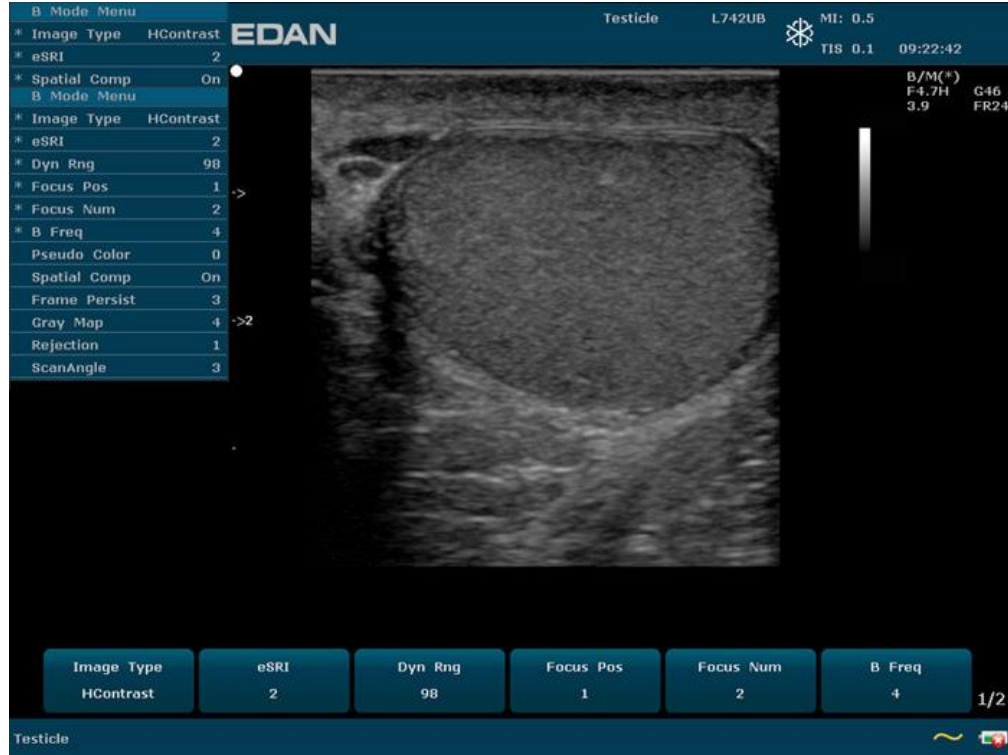

Testicle

# Small Parts & Musculoskeletal / EDAN U50



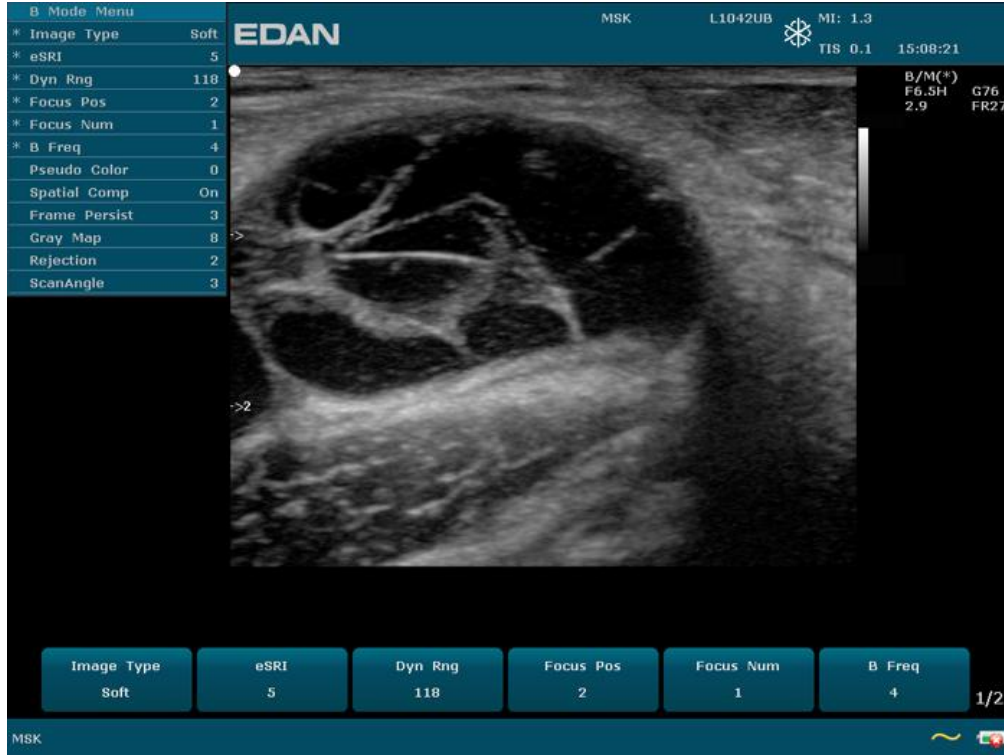

# Small Parts & Musculoskeletal / EDAN U50



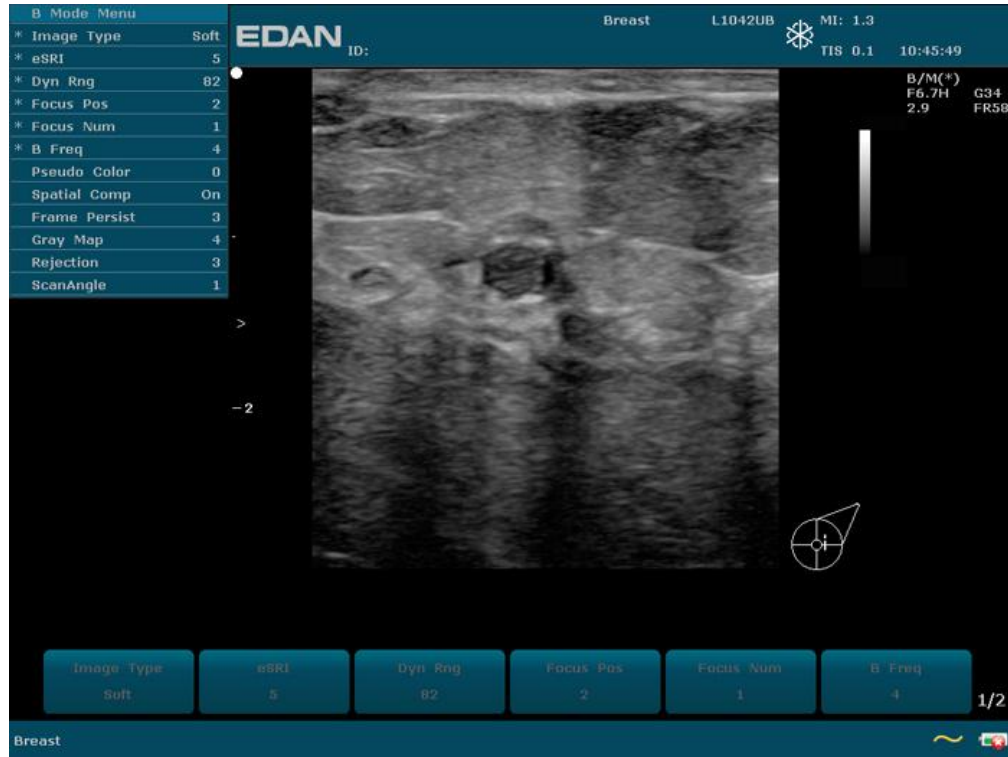

Breast

# Small Parts & Musculoskeletal / EDAN U50



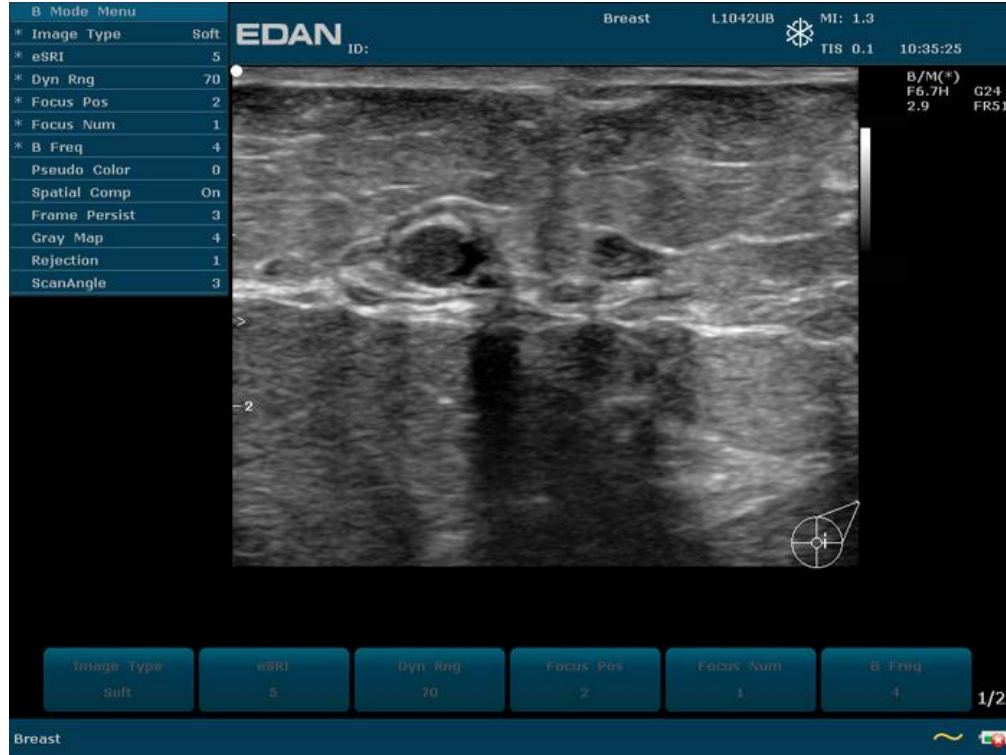

Breast 2

# Small Parts & Musculoskeletal / EDAN U50



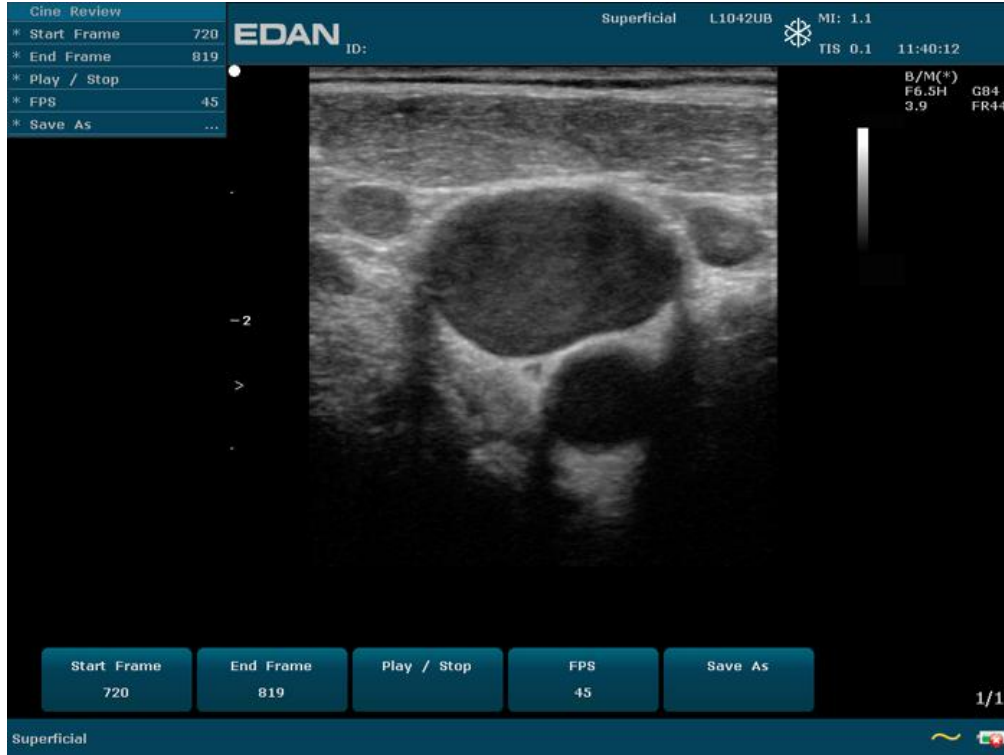

Cervical Lymph Nodes

# Small Parts & Musculoskeletal / EDAN U50



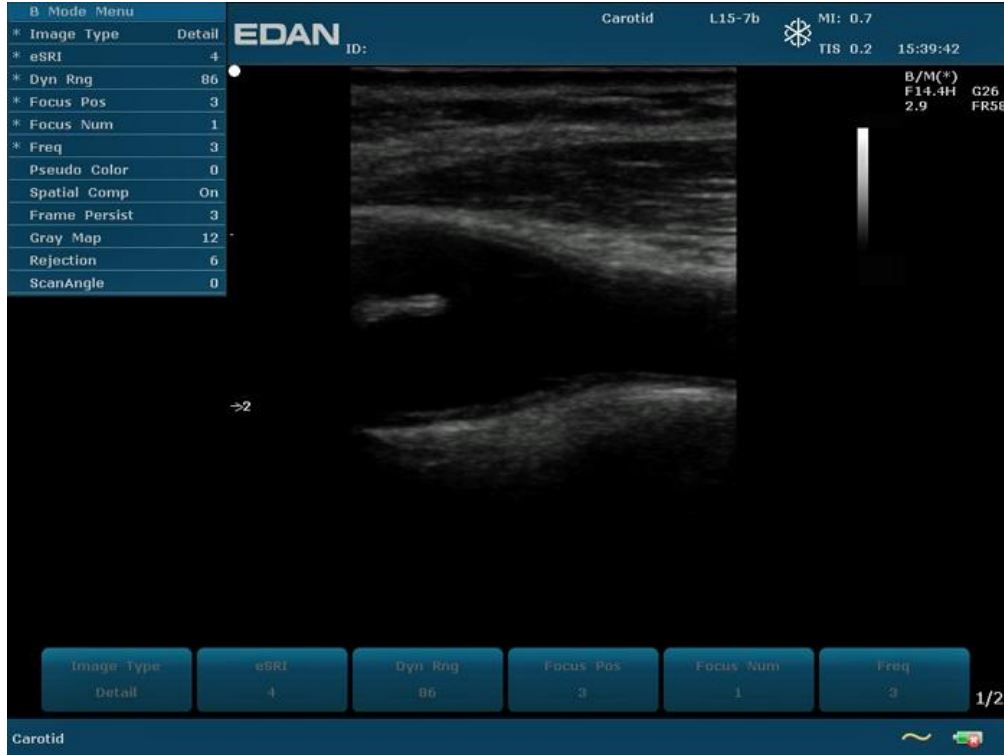

Cervical node jugular vein

# Small Parts & Musculoskeletal / EDAN U50



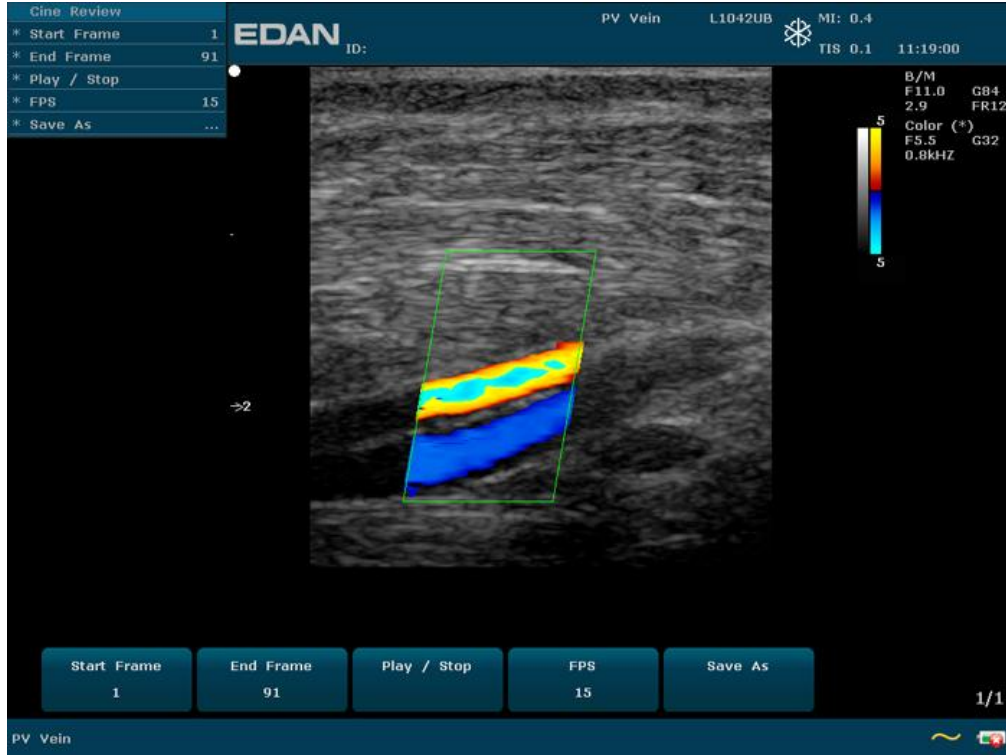

Color Doppler - lower extremity

# Small Parts & Musculoskeletal / EDAN U50



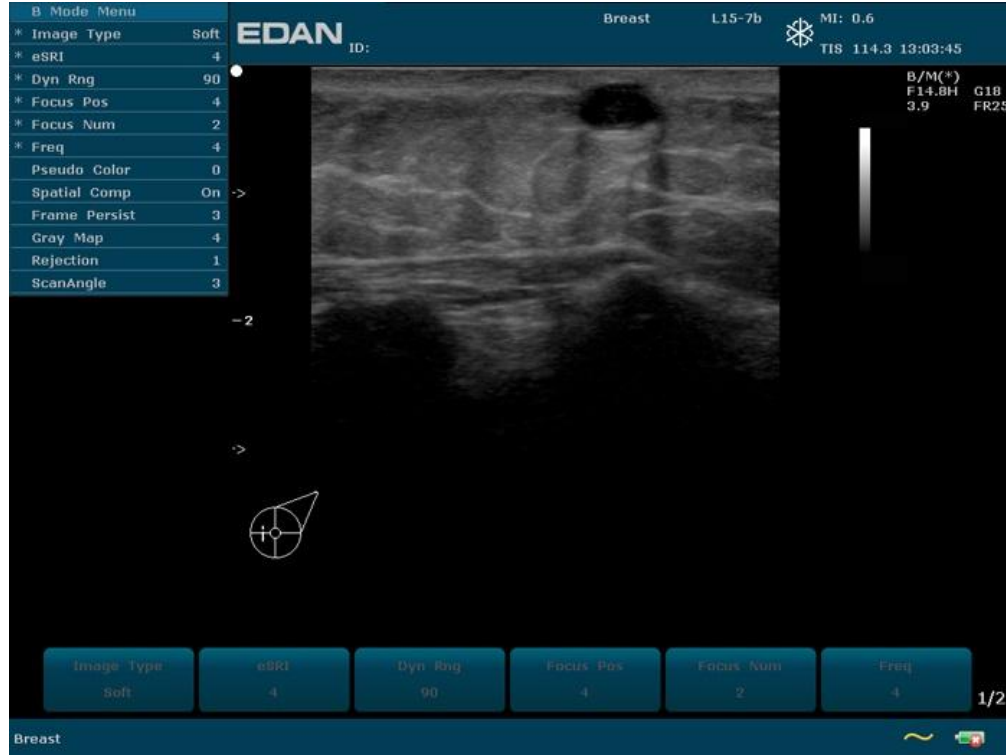

Complex breast cyst



# Small Parts & Musculoskeletal / EDAN U50



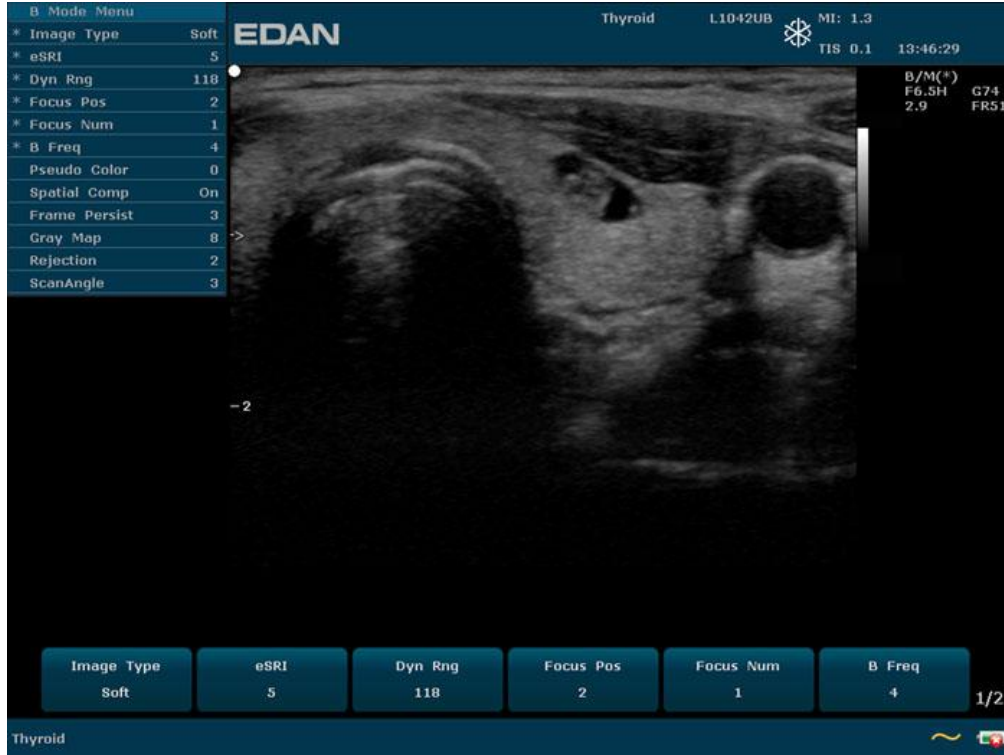

Complex Thyroid Mass

# Small Parts & Musculoskeletal / EDAN U50



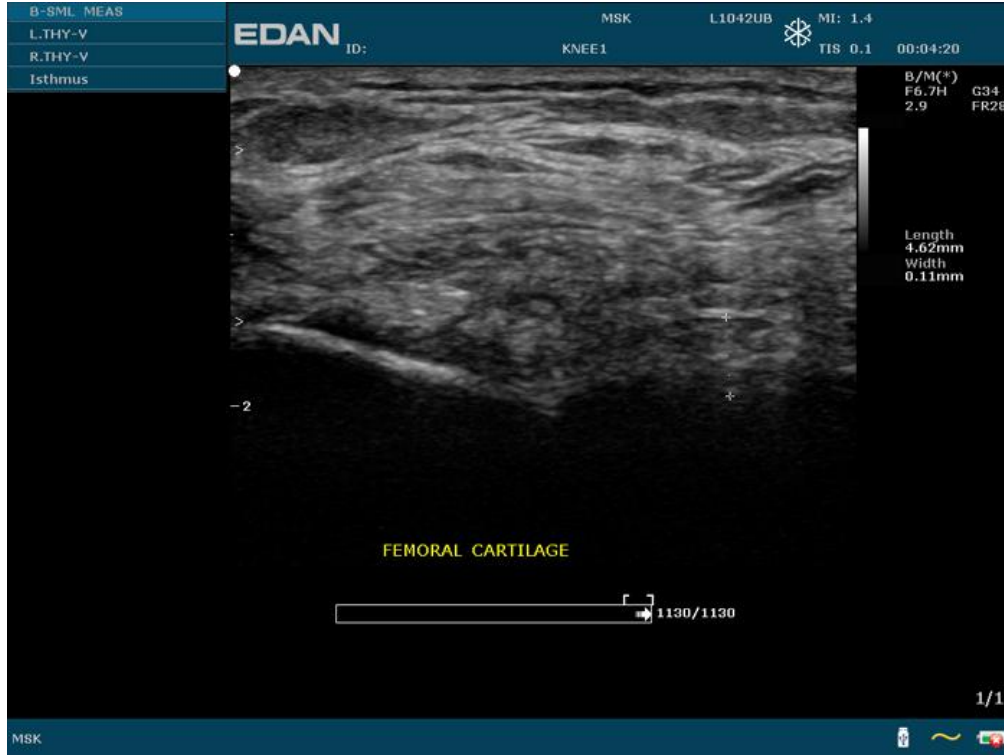

Femoral Cartilage

# Small Parts & Musculoskeletal / EDAN U50



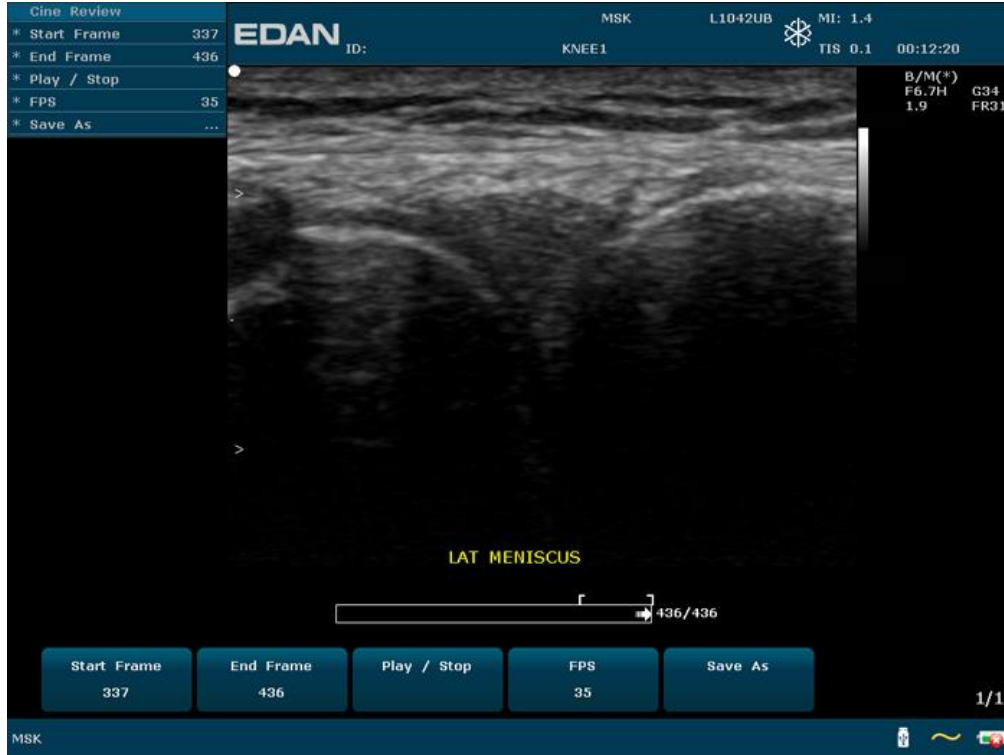

Lateral Meniscus

# Small Parts & Musculoskeletal / EDAN U50



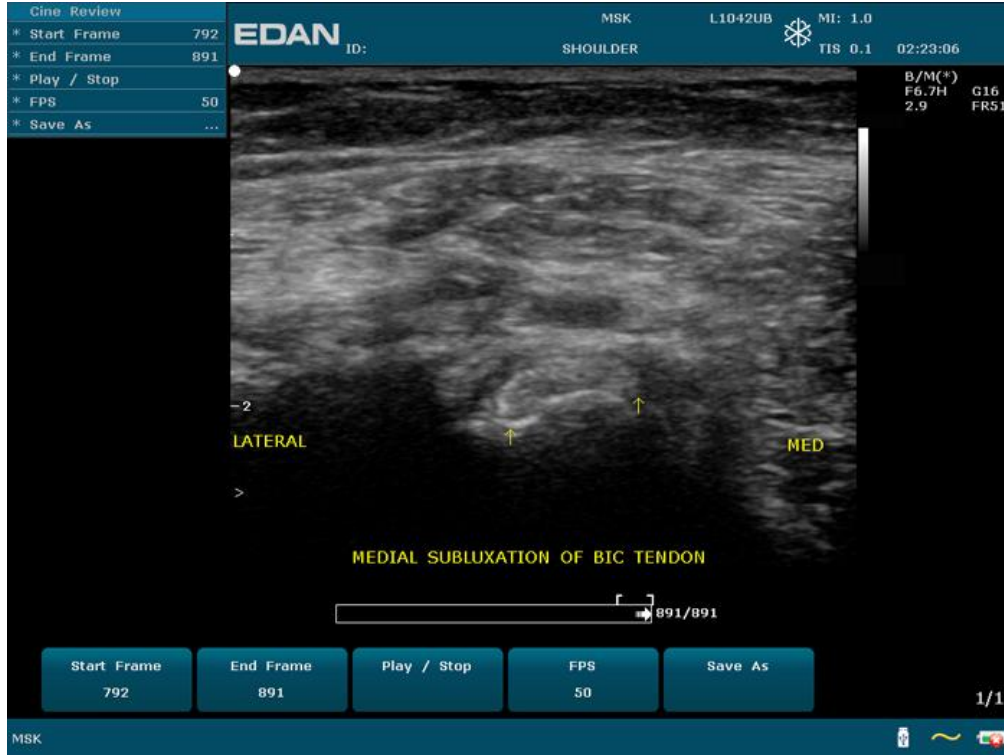

Subluxation - Biceps Tendon

# Small Parts & Musculoskeletal / EDAN U50



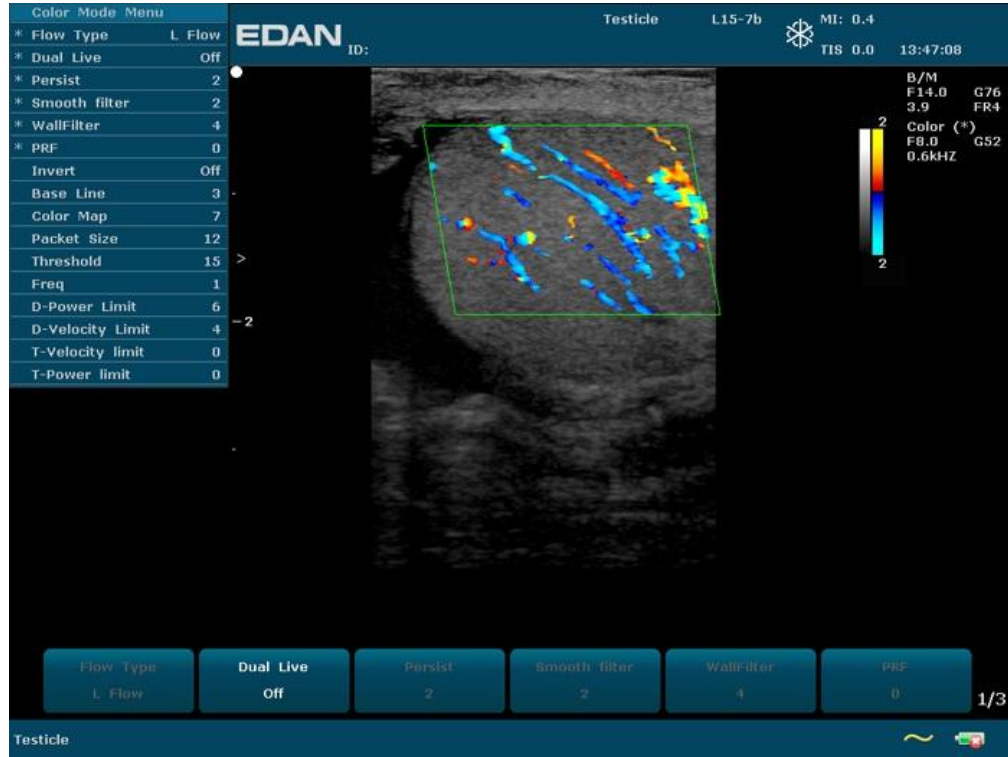

Testicular color Doppler

# Vascular / EDAN U50



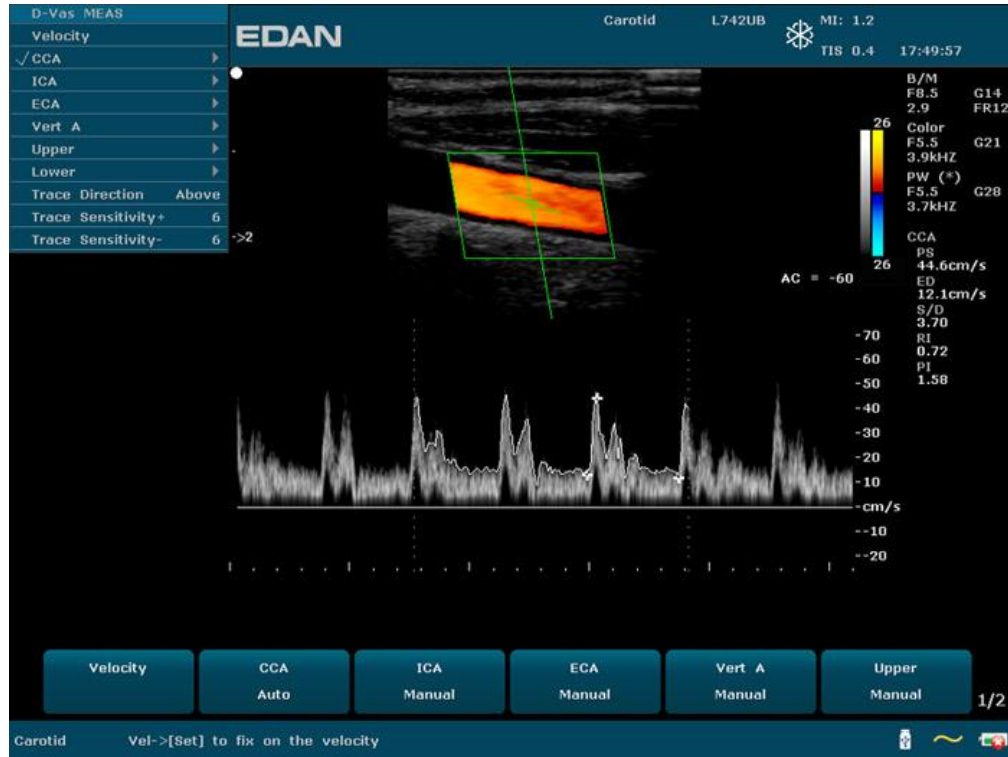

Carotid auto doppler

# Vascular / EDAN U50



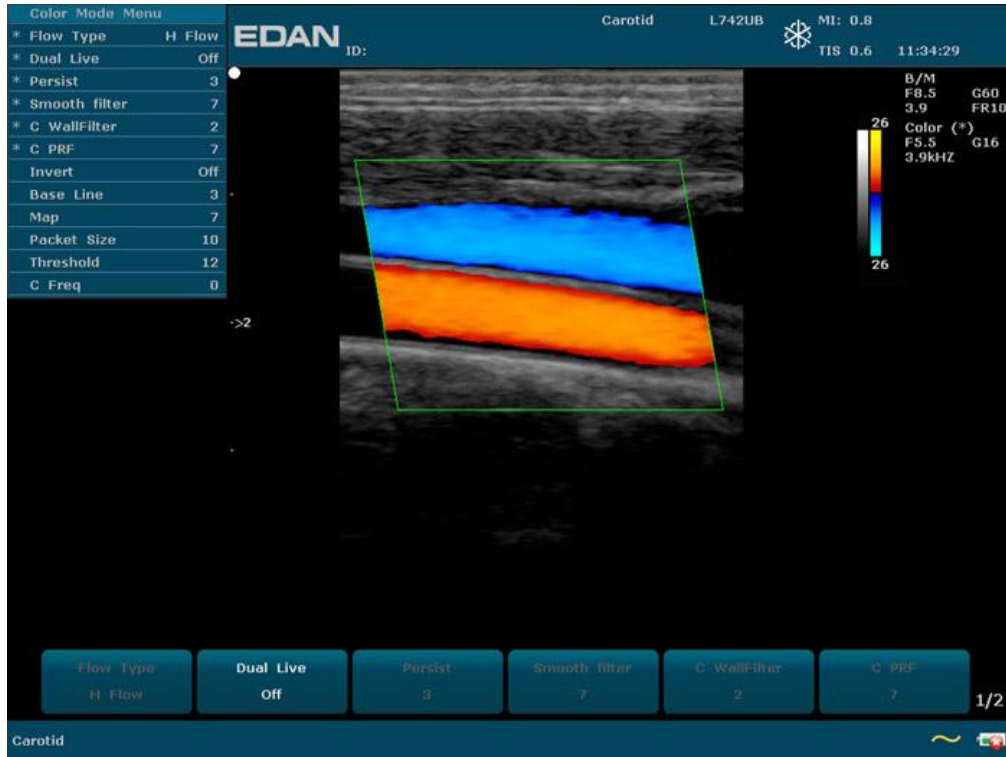

Carotid, Jugular

# Vascular / EDAN U50



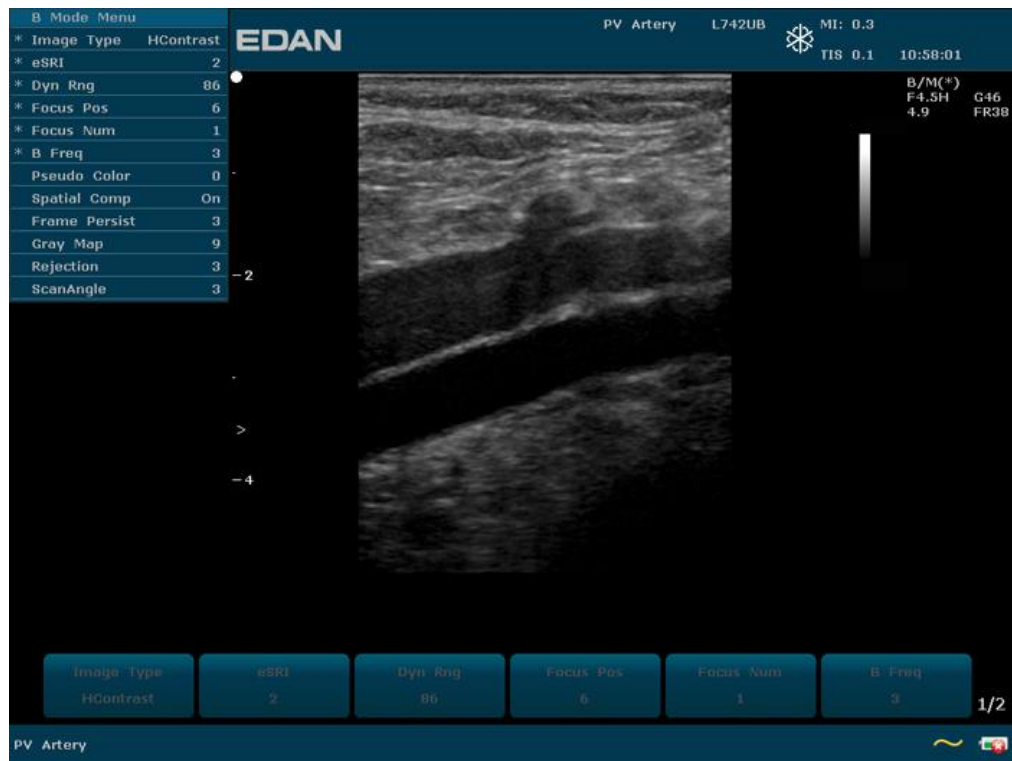

Popliteal Vein and Artery